Interventional Radiology

Dr.Vishal N. Bakare
MD, DNB, FVIR

Budd Chiari Syndrome





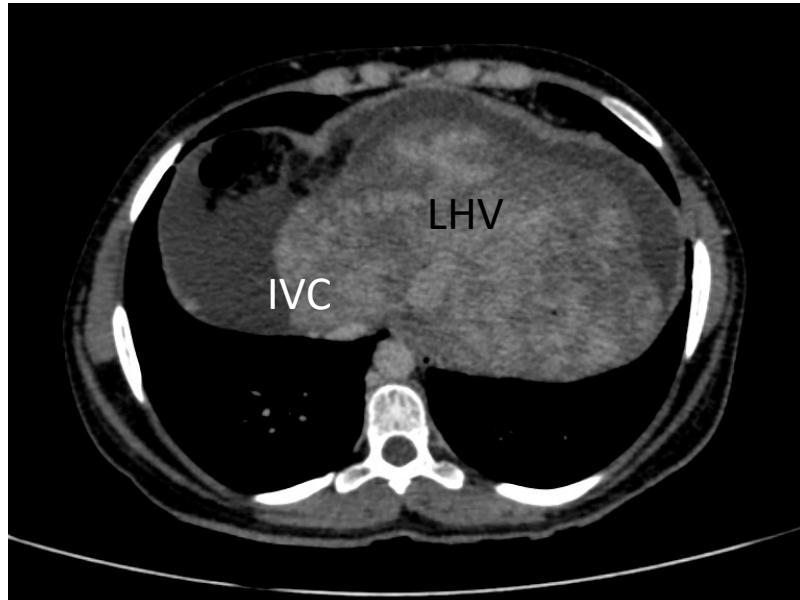

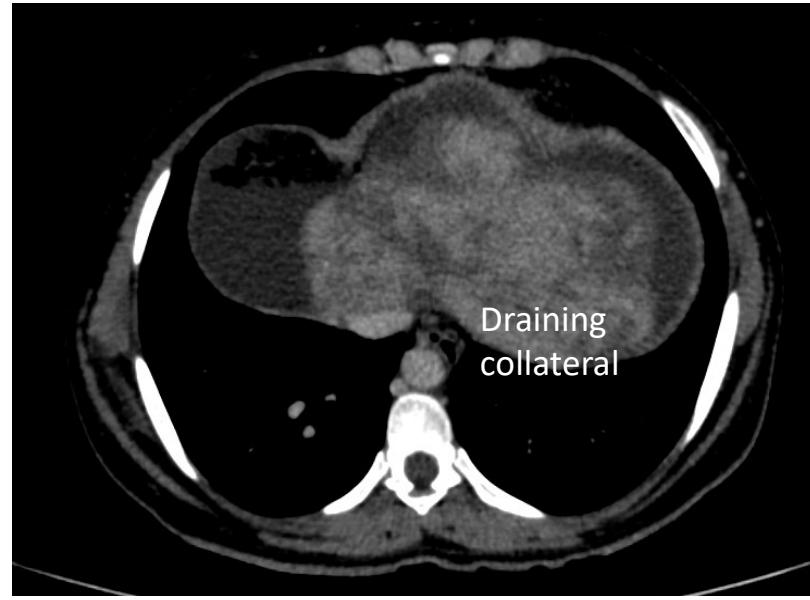

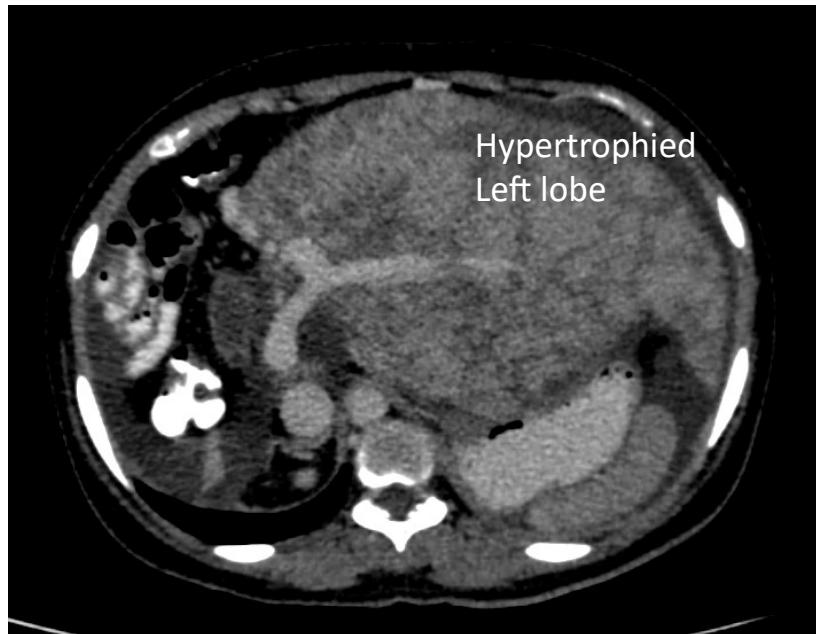

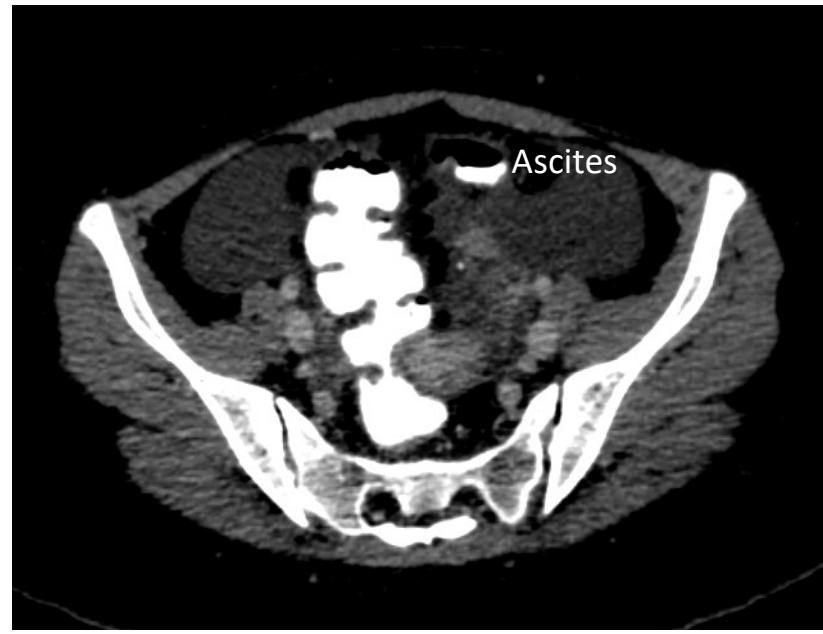

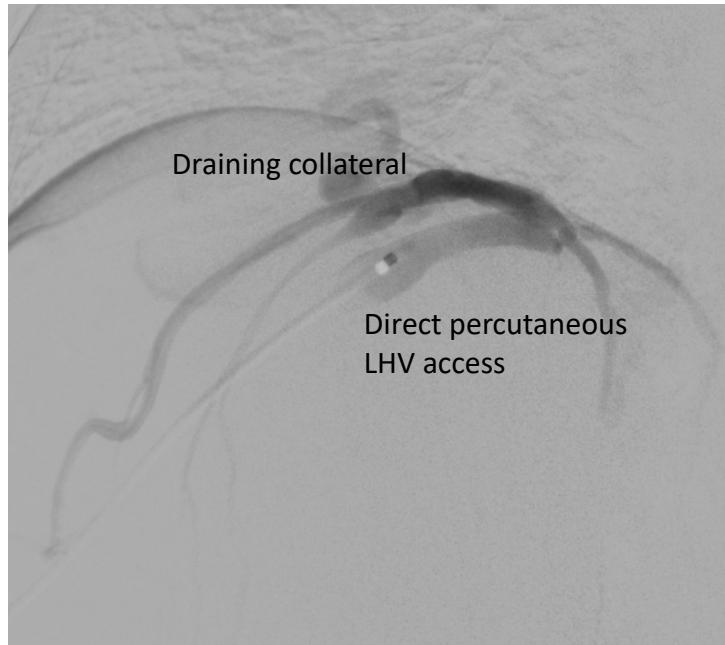

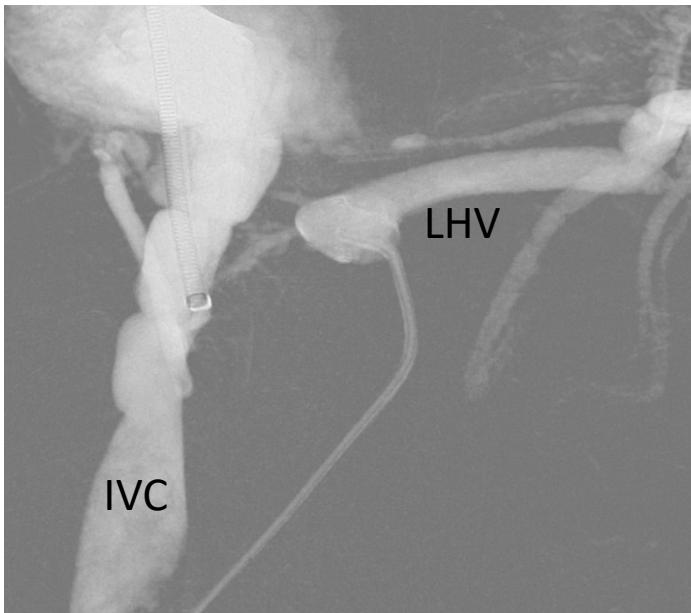

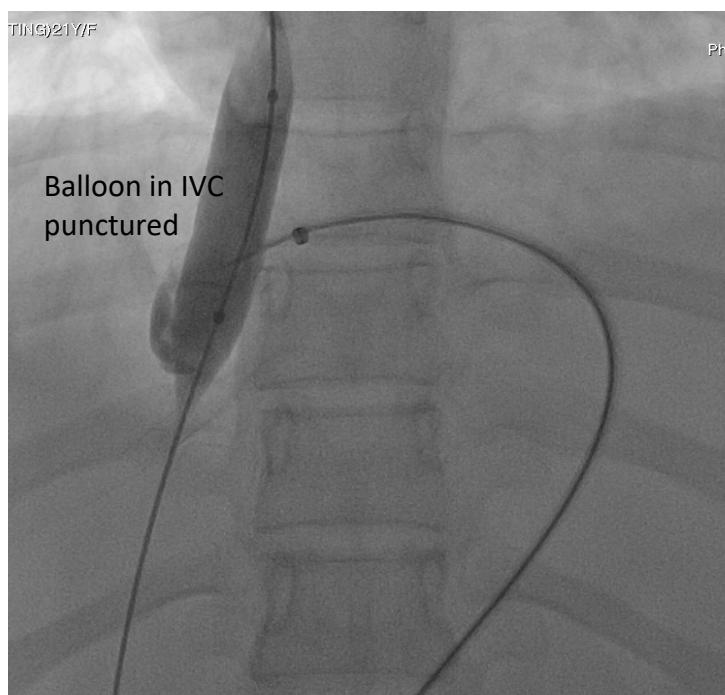

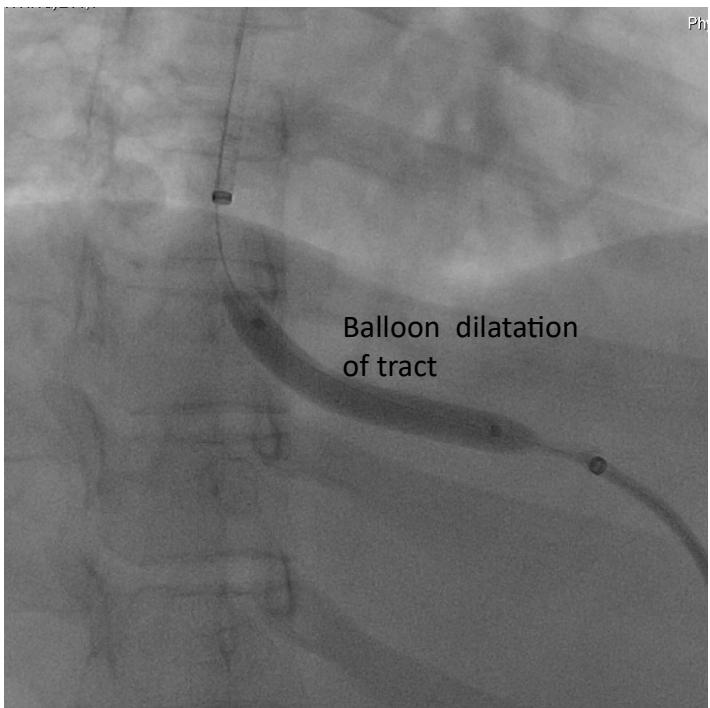

21Y/F

Phy

Flow across
Stent

Stent

Coils in percutaneous tract

Case done by Dr.Kiran Naiknaware and Dr.Vishal Bakare

Hepatocellular Carcinoma





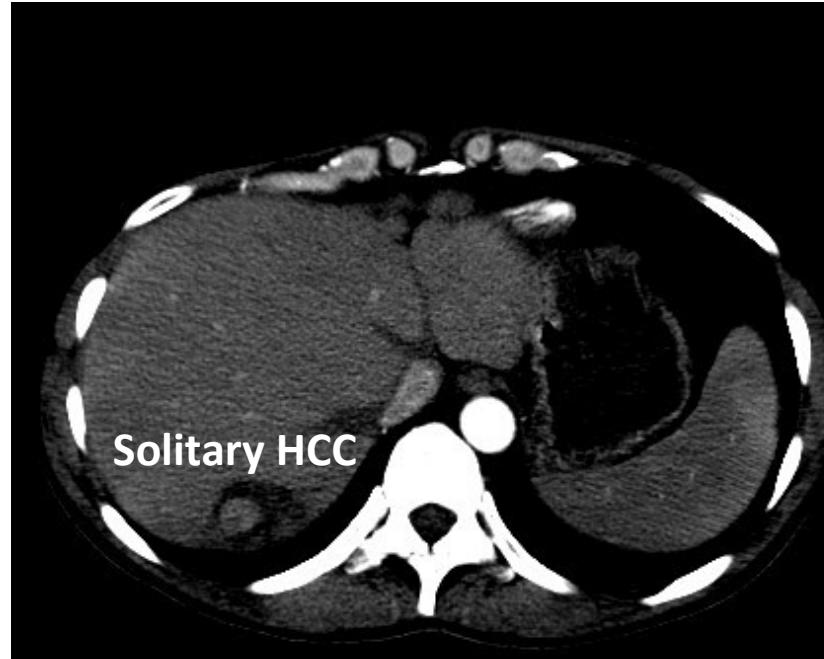

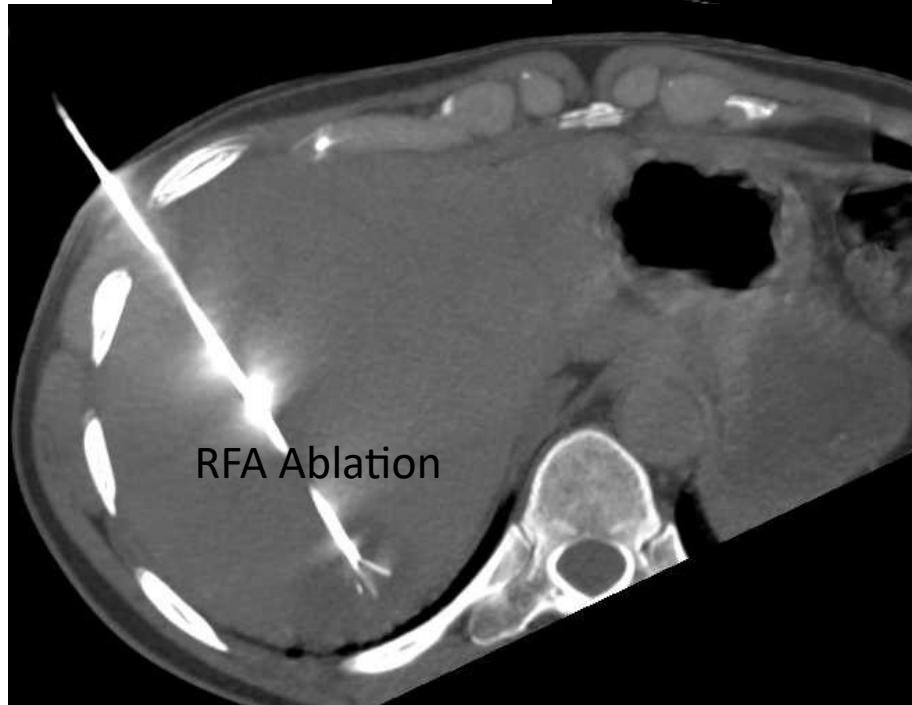

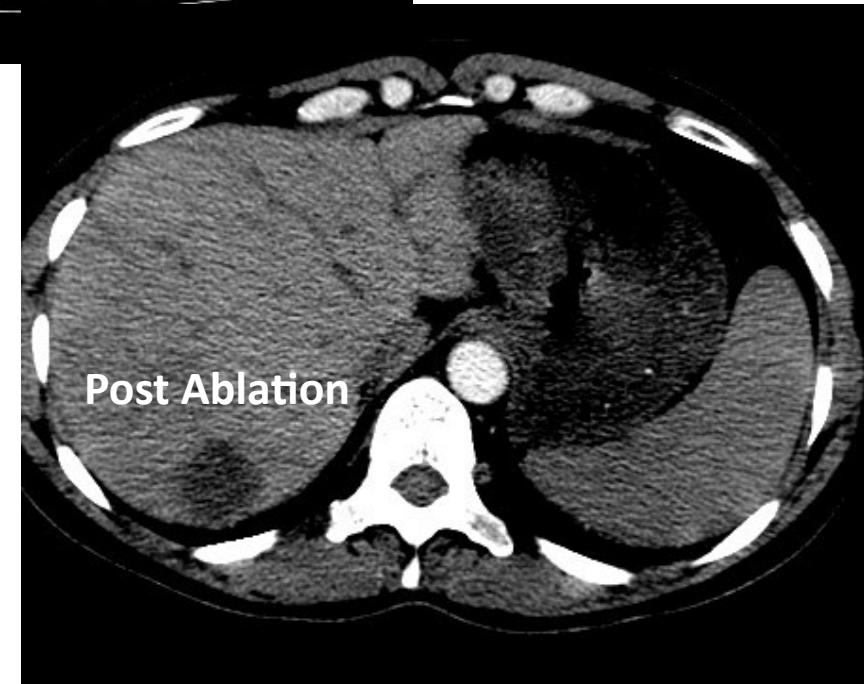

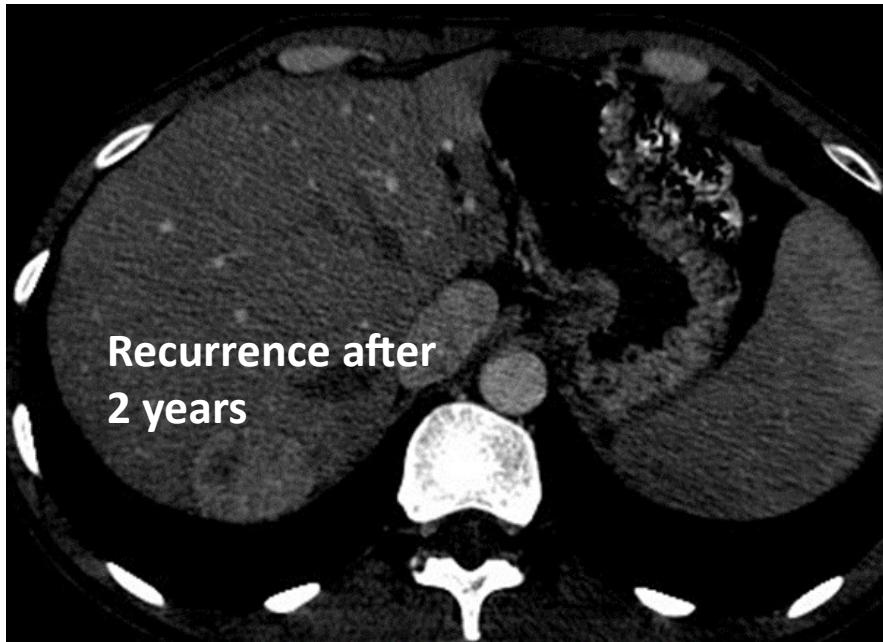

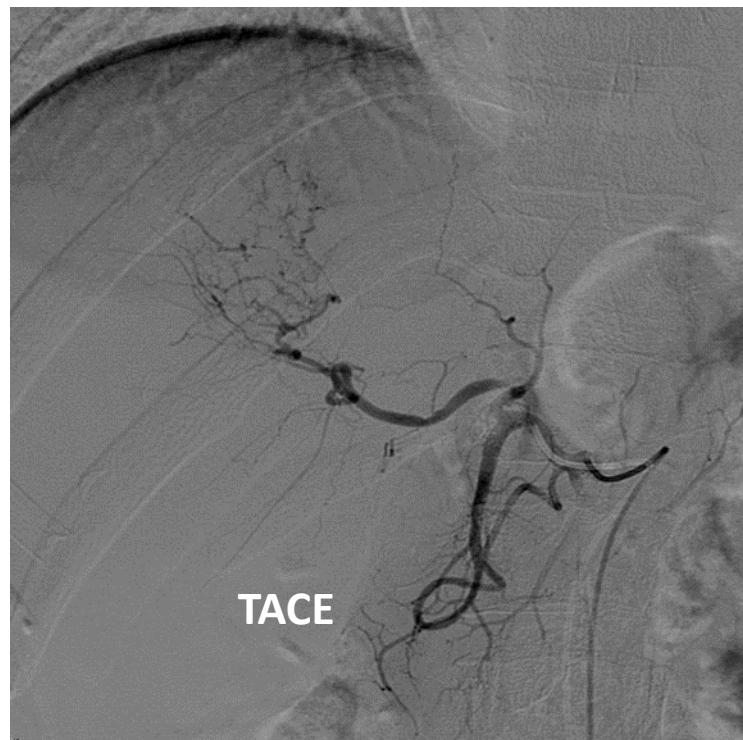

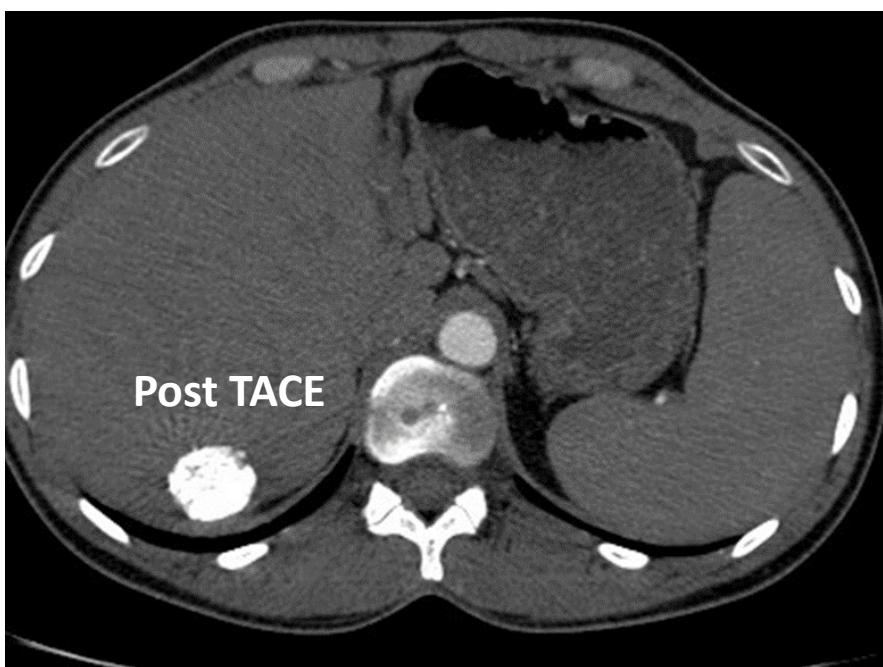

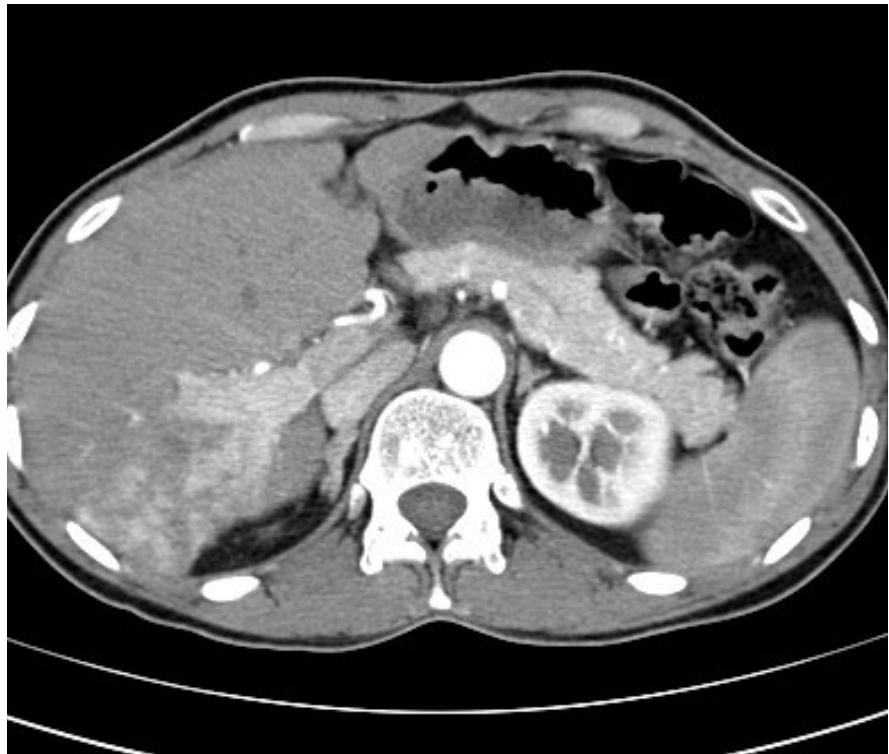

**Recurrence after 4 years
With PVT**

Post Radioembolisation

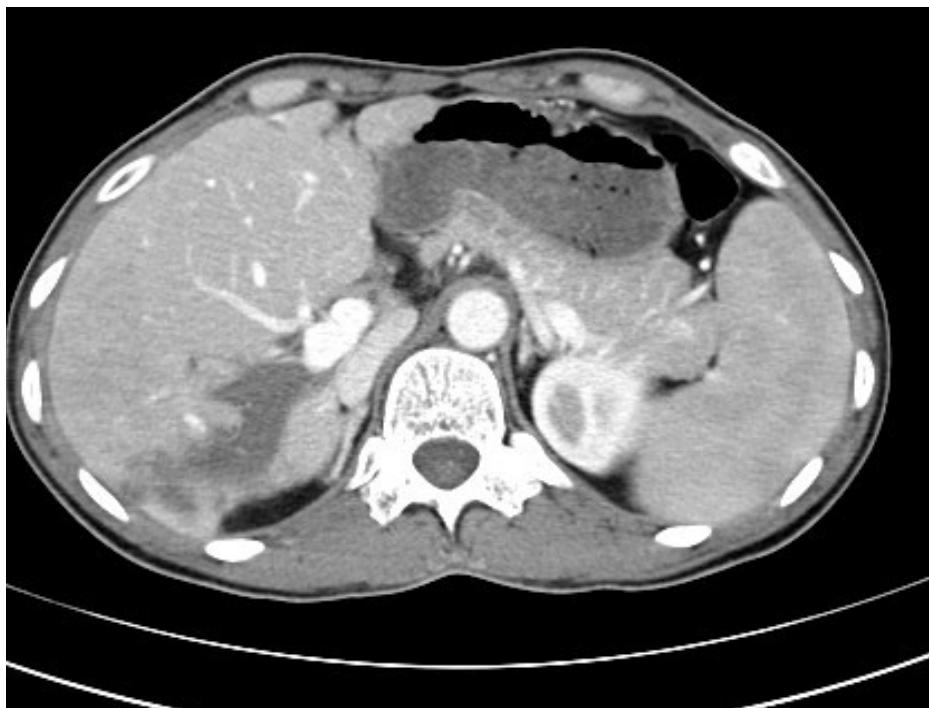

RFA Ablation of Liver Metastasis



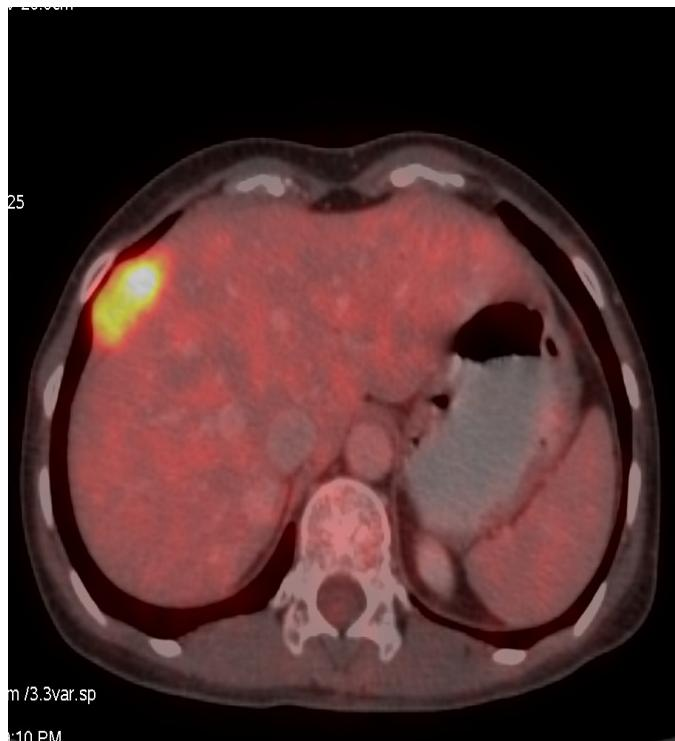

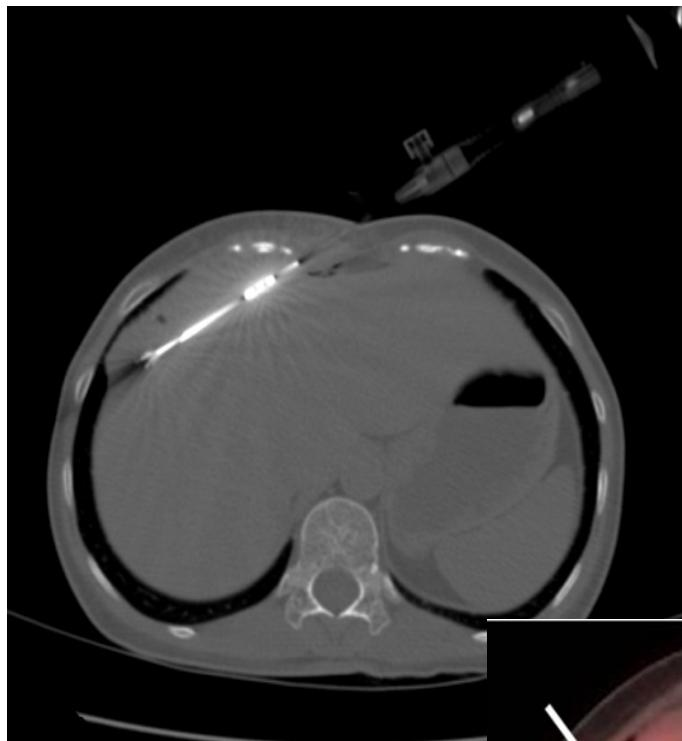

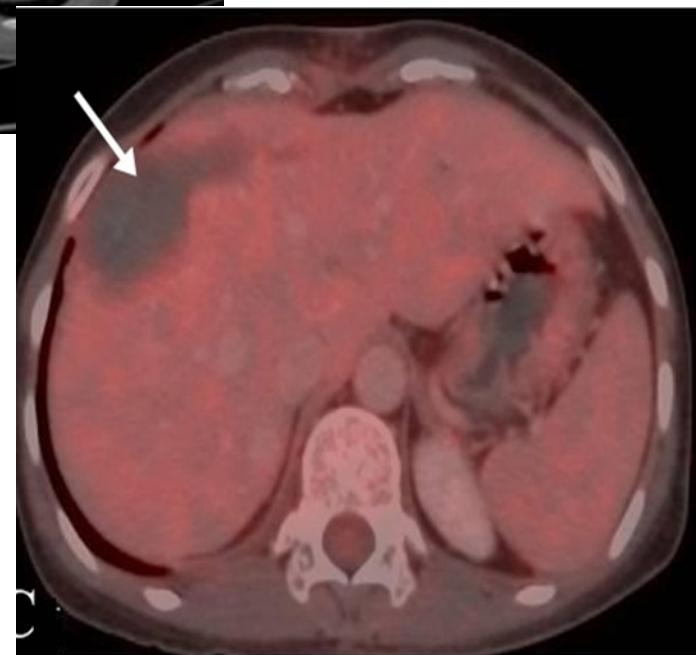

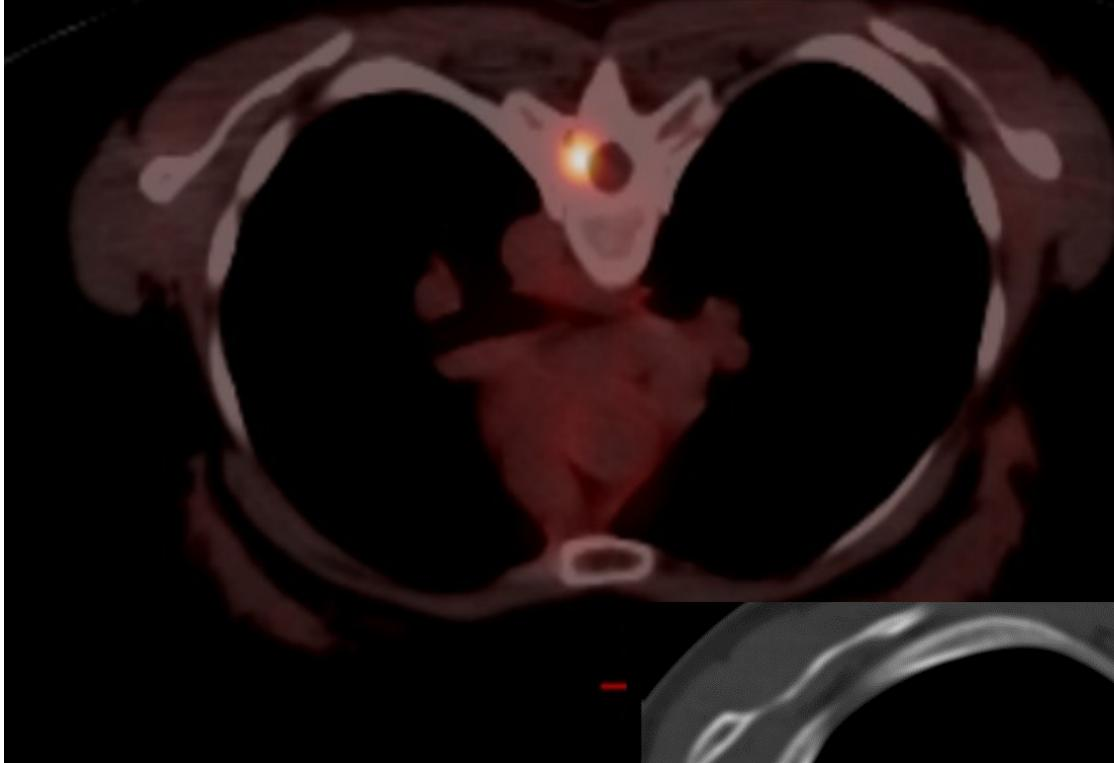

RFA Ablation of Osteoid Osteoma





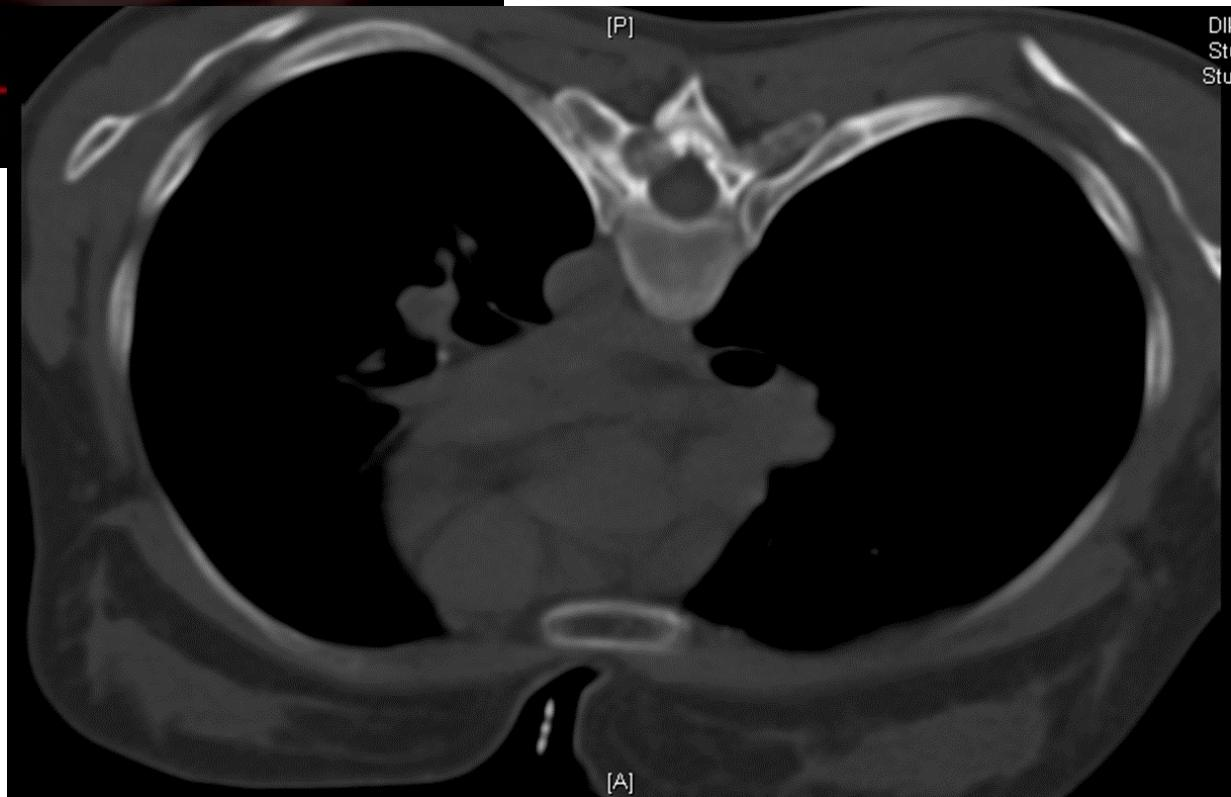

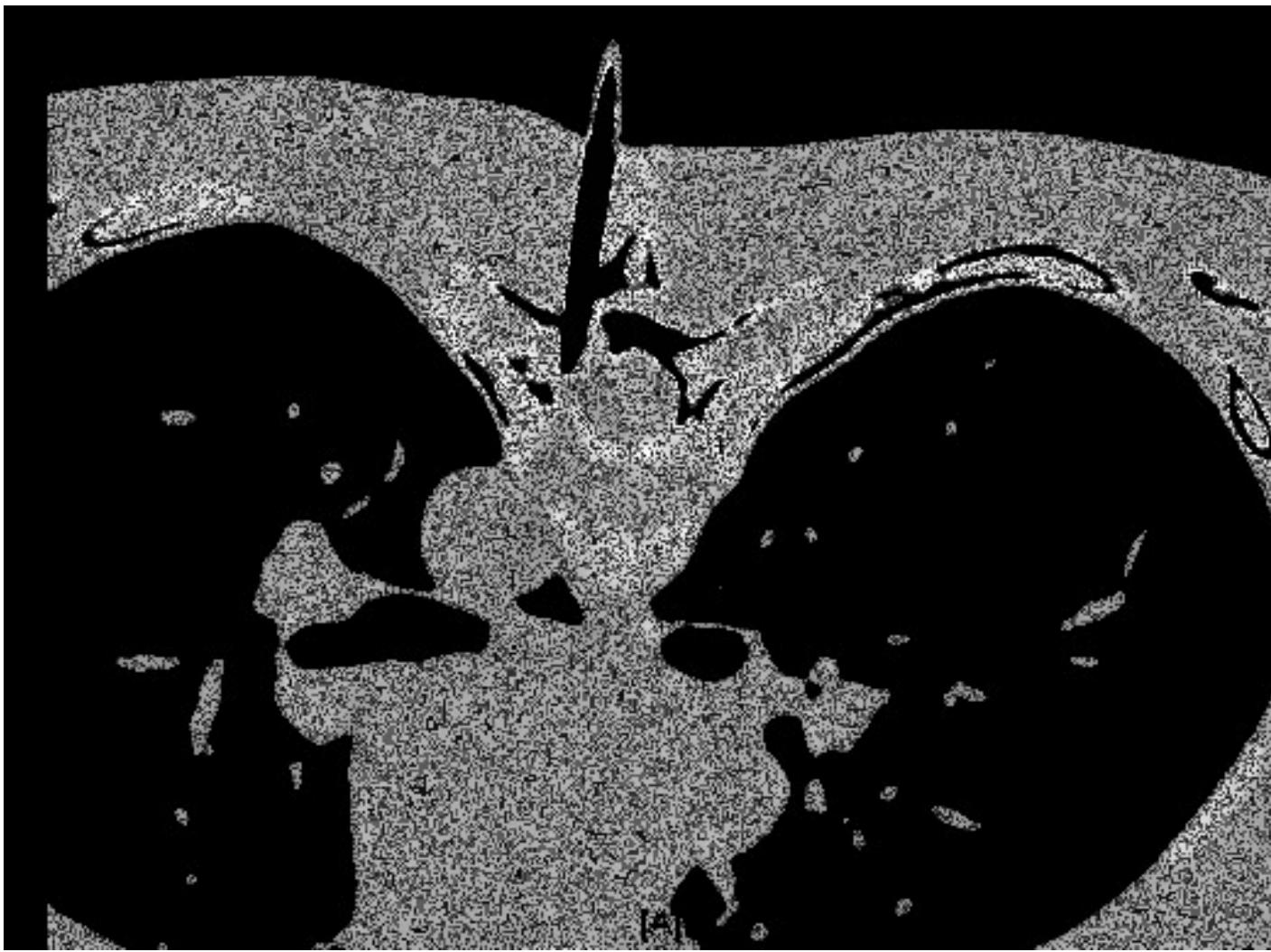

RFA Ablation of RCC





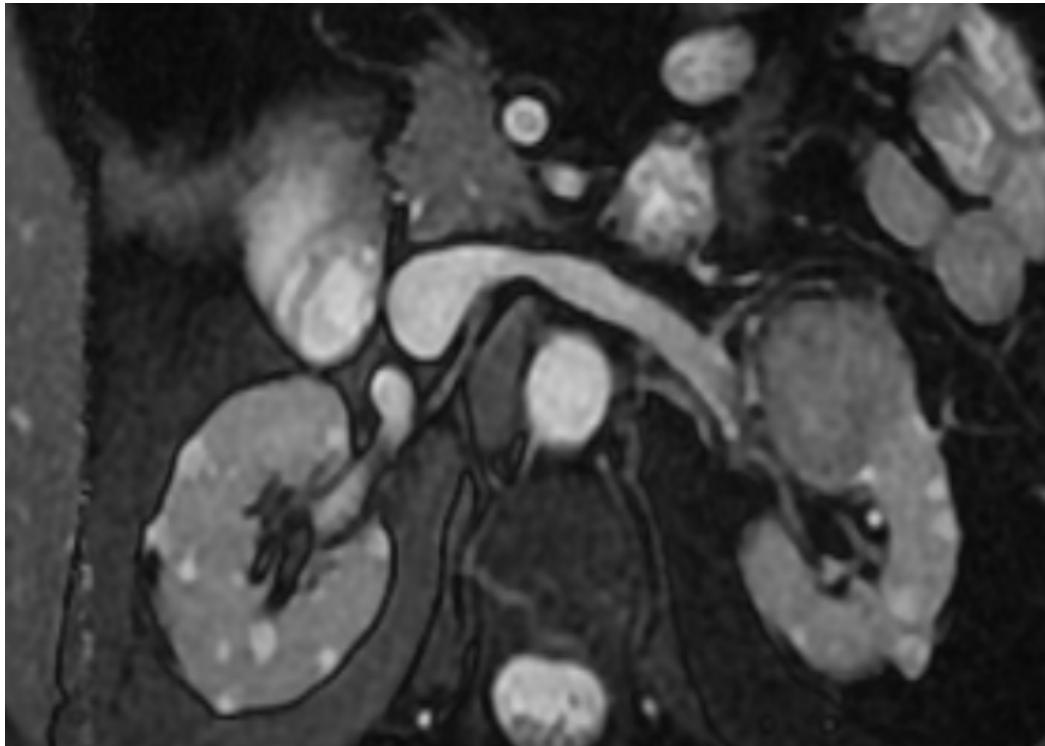

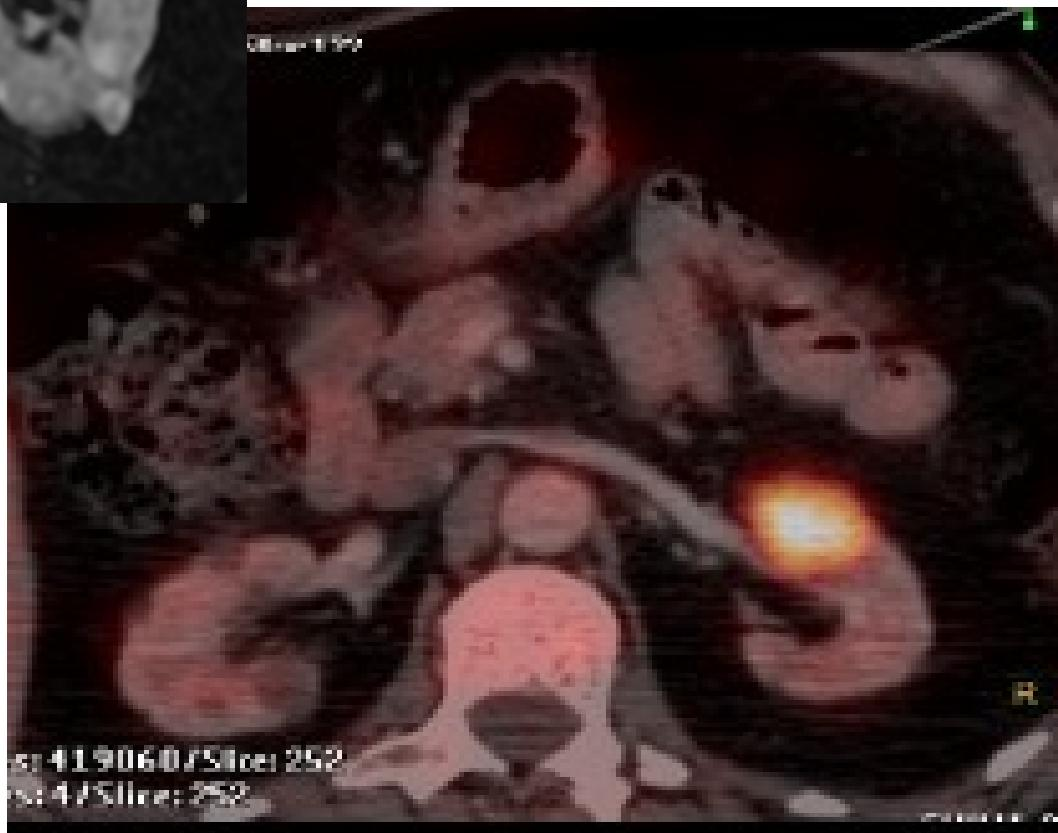

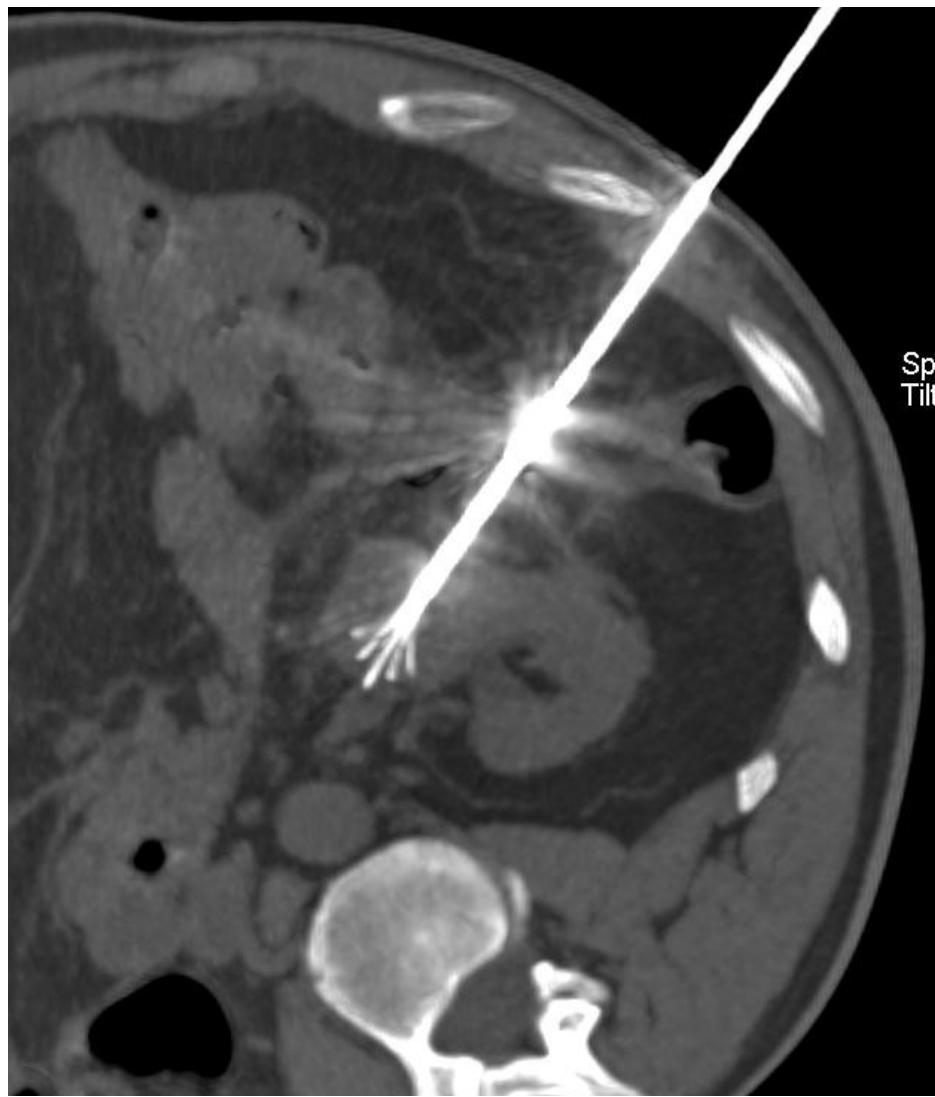

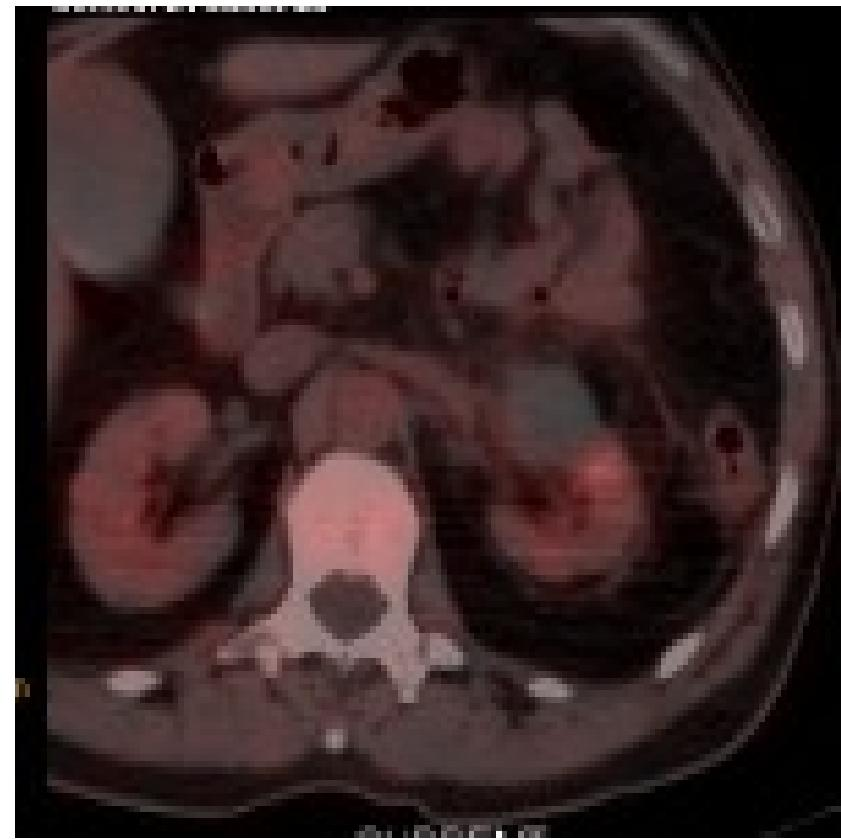

Post RFA

Lymphangiography



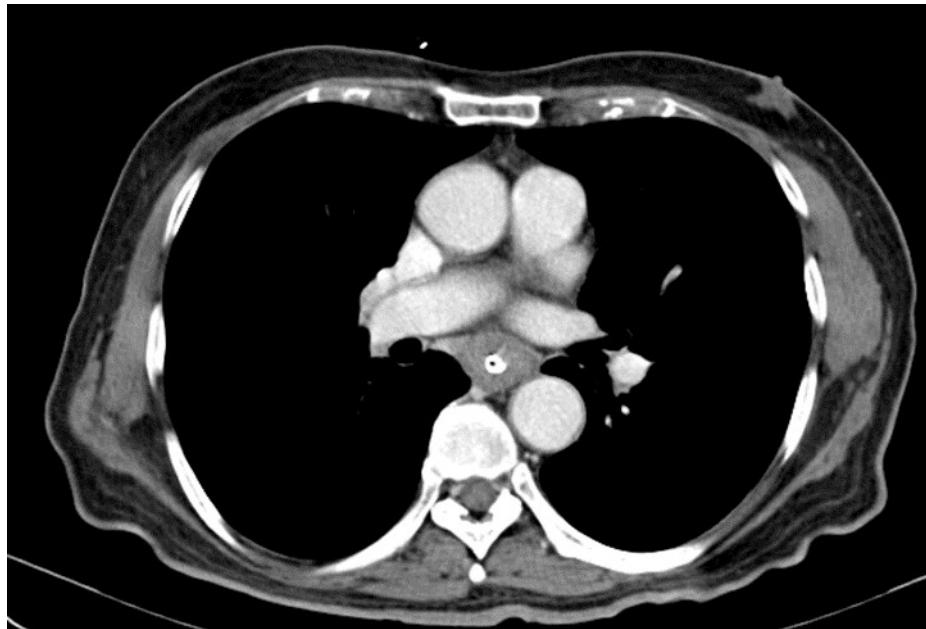

Case of carcinoma esophagus

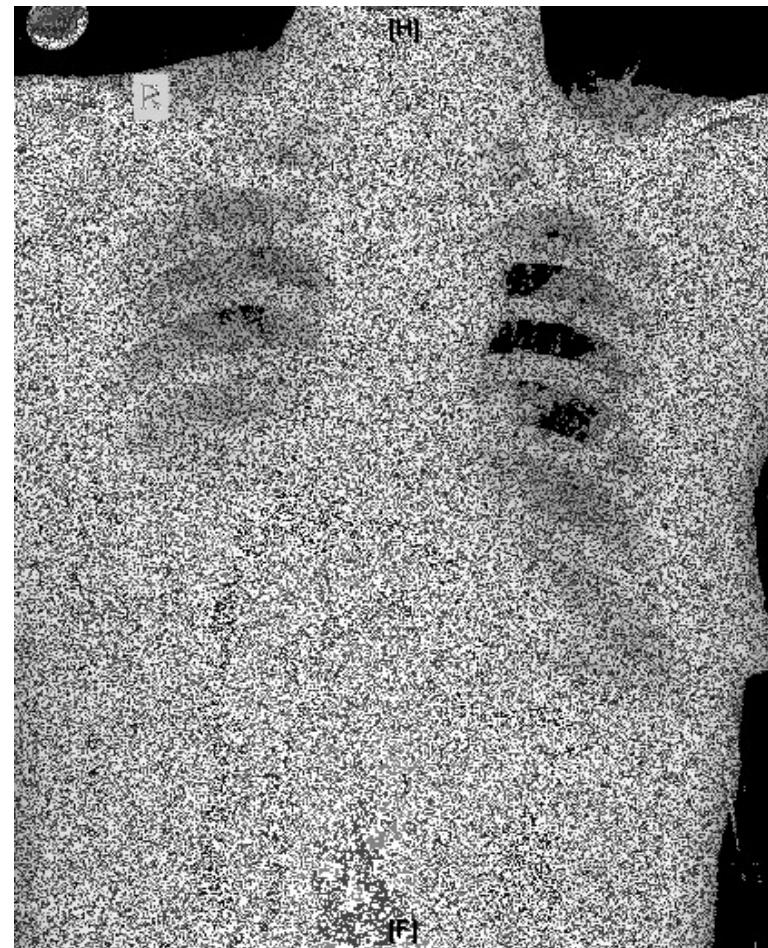

Post operative Chylous effusion



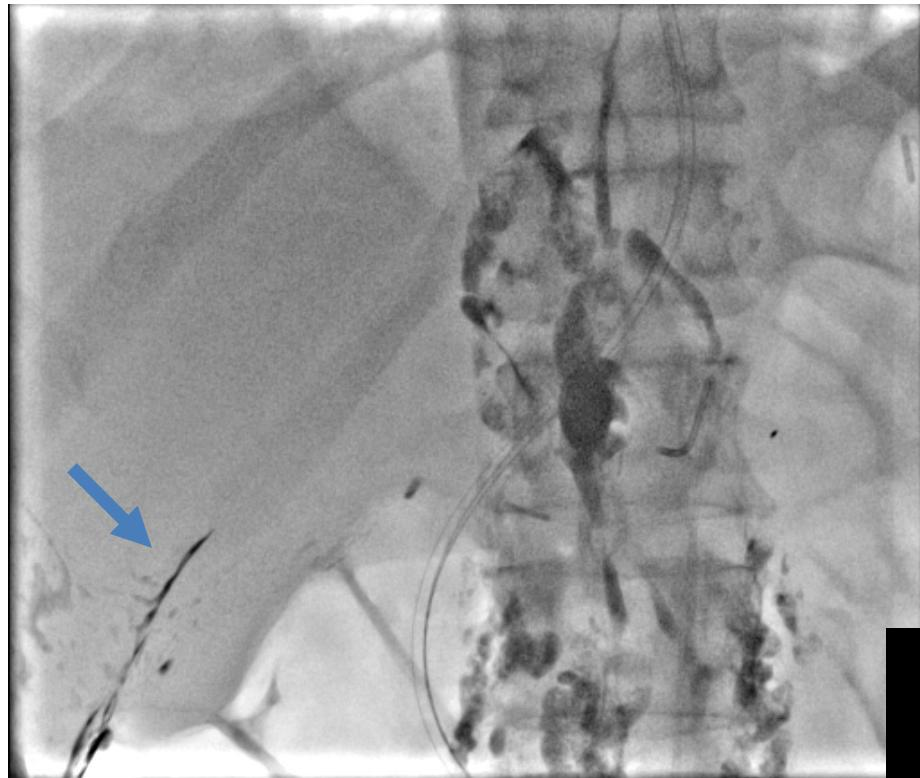

Leak from
Retroperitoneal lymphatics





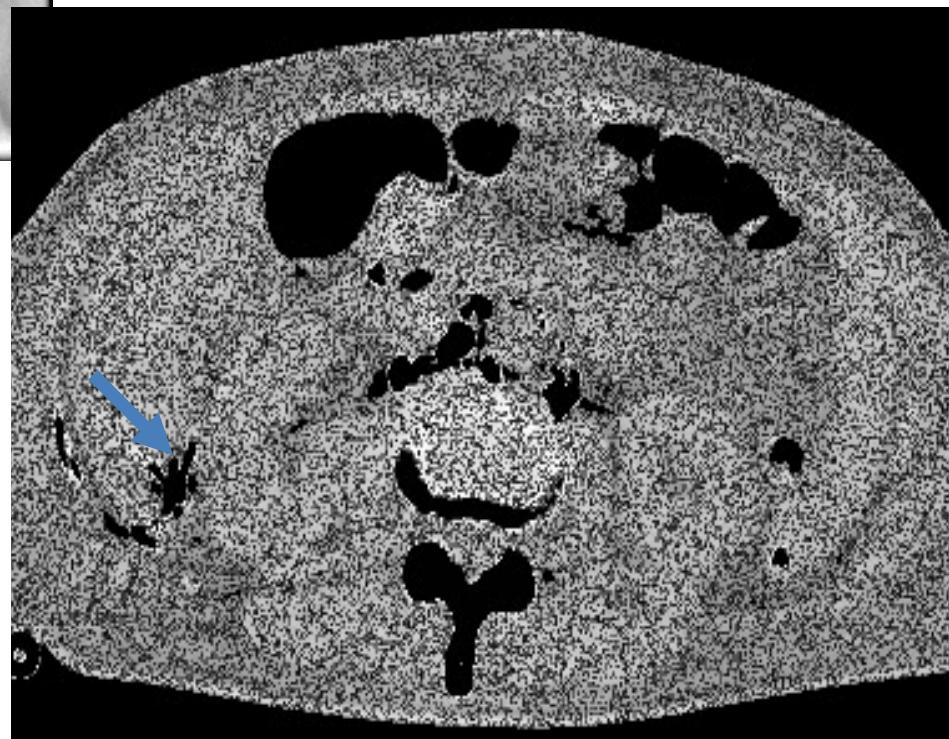

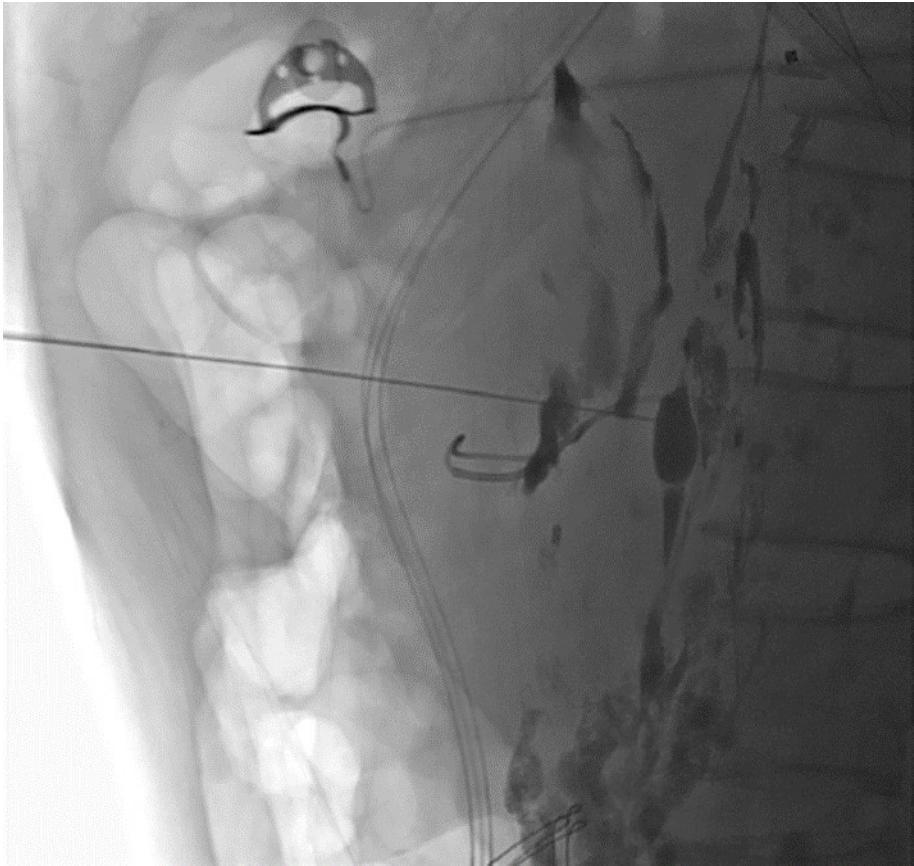

Direct Percutaneous puncture of Cysterna Chyle
with Glue embolisation

