

# CASE PRESENTATION

- -
- SURGERY+++++++-

DR. HARI PRATHYUSHA

RESIDENT - MCH PLASTIC

# CASE PRESENTATION :

➤ 45Y/M

➤ FALL FROM STAIRCASE - INJURY OF LEFT EAR PINNA



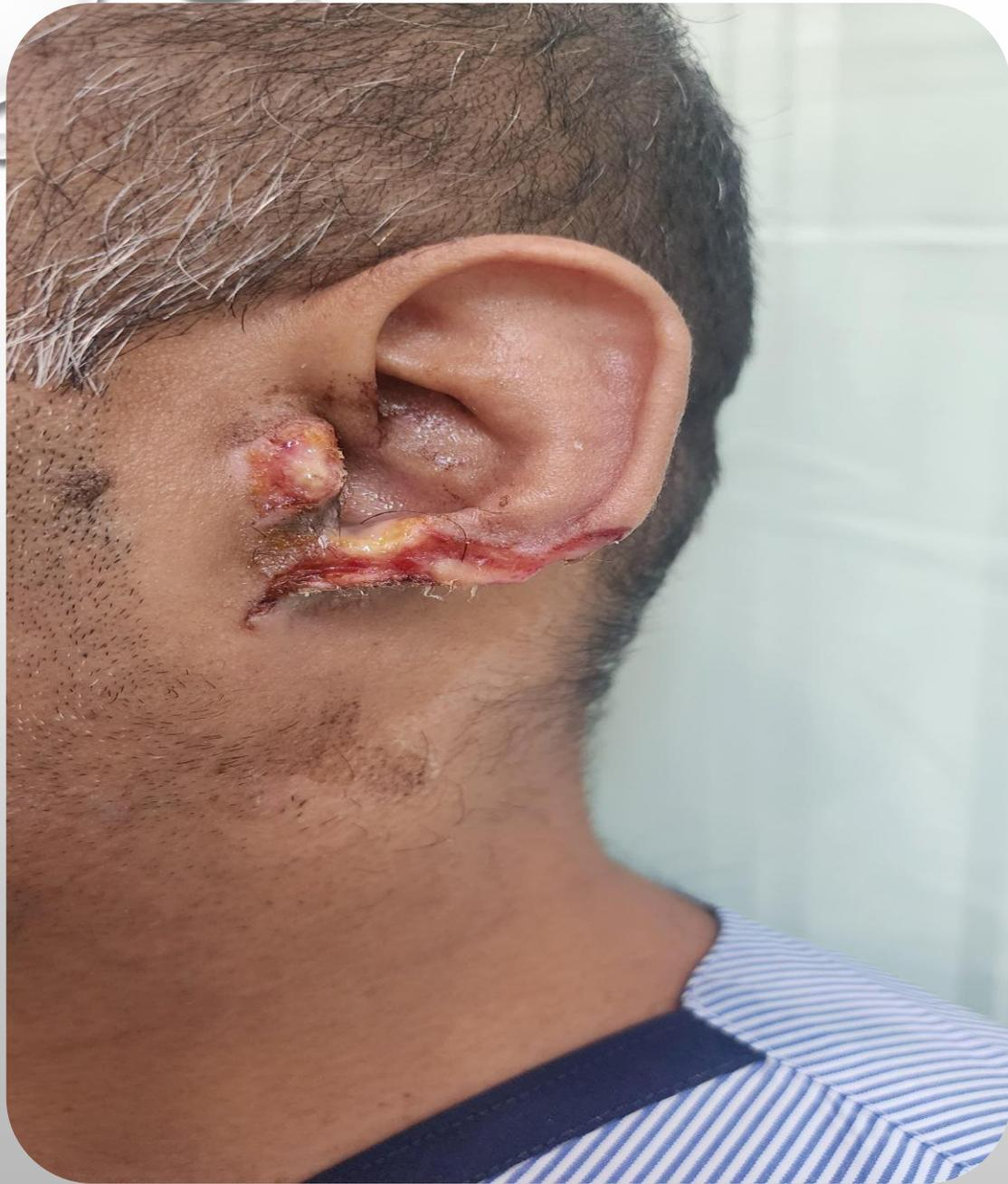

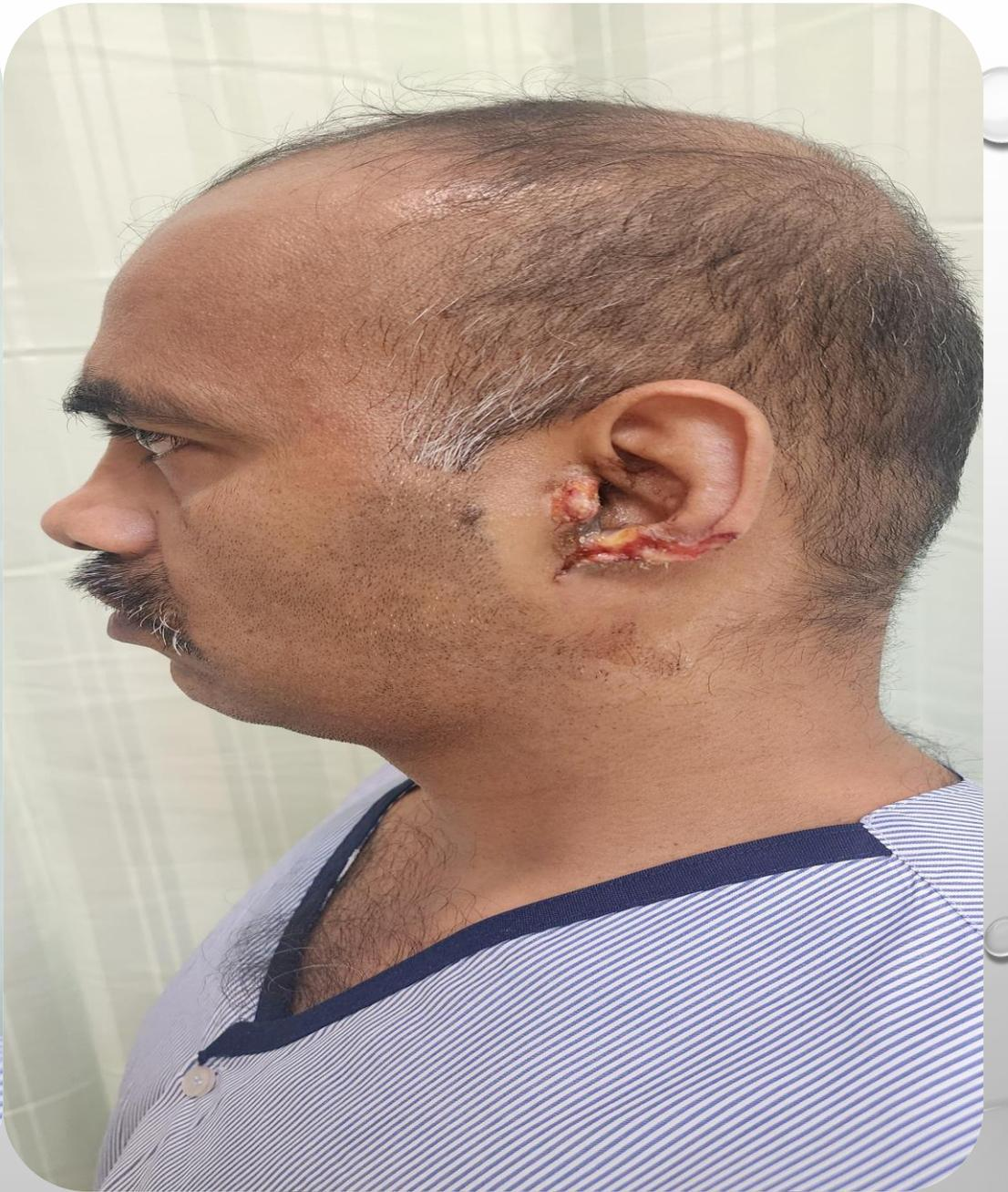

# INTRA OP...







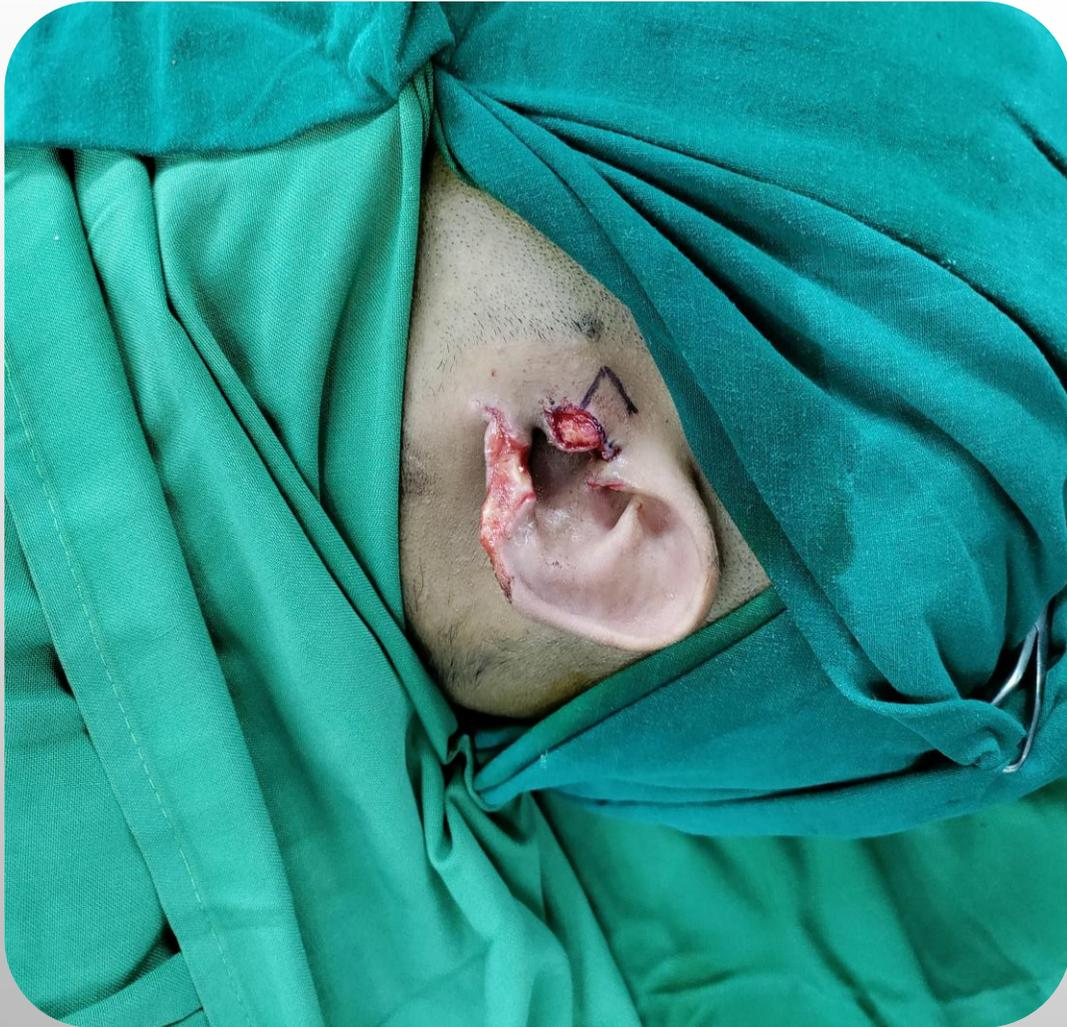

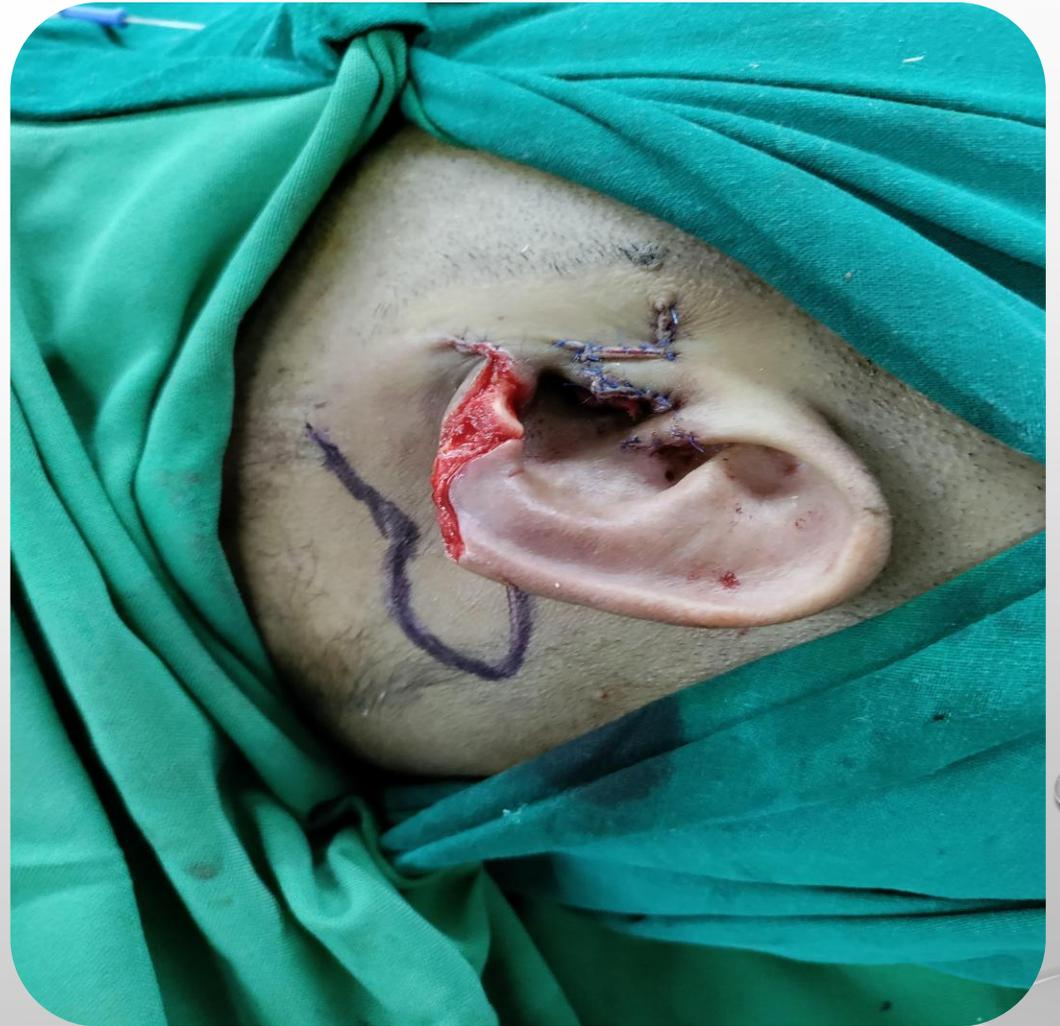

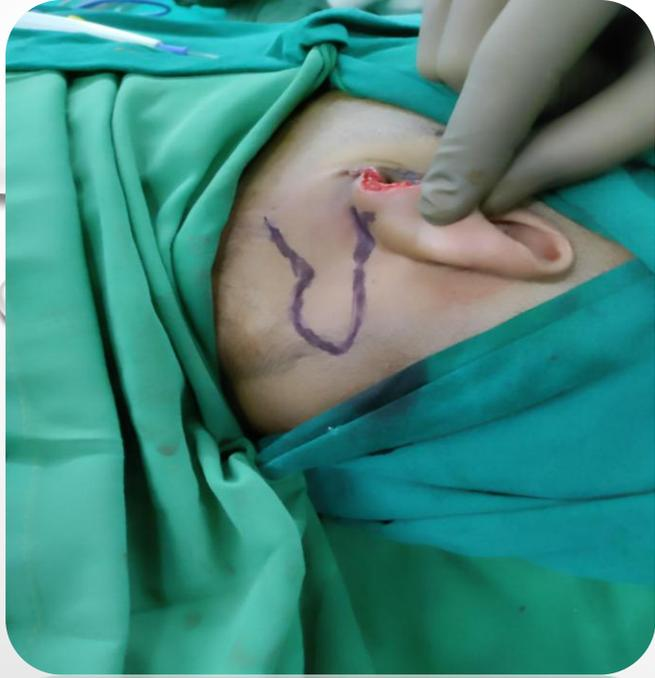

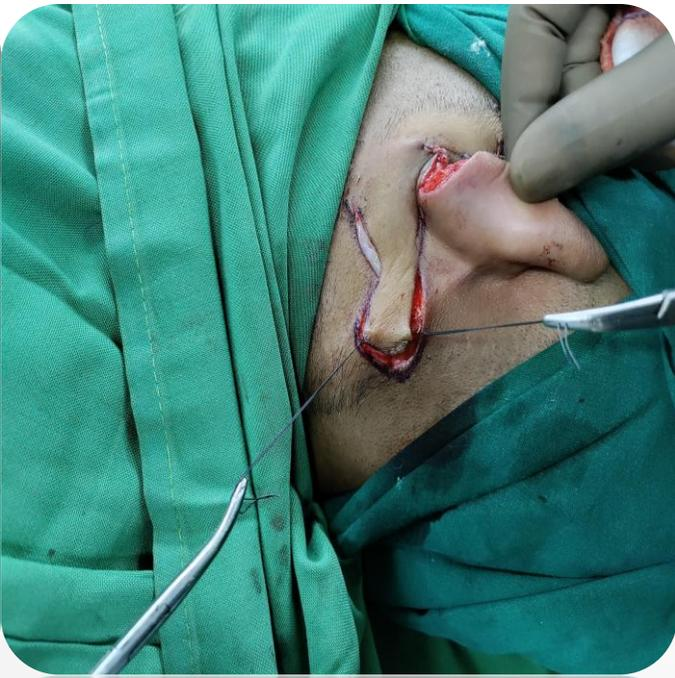

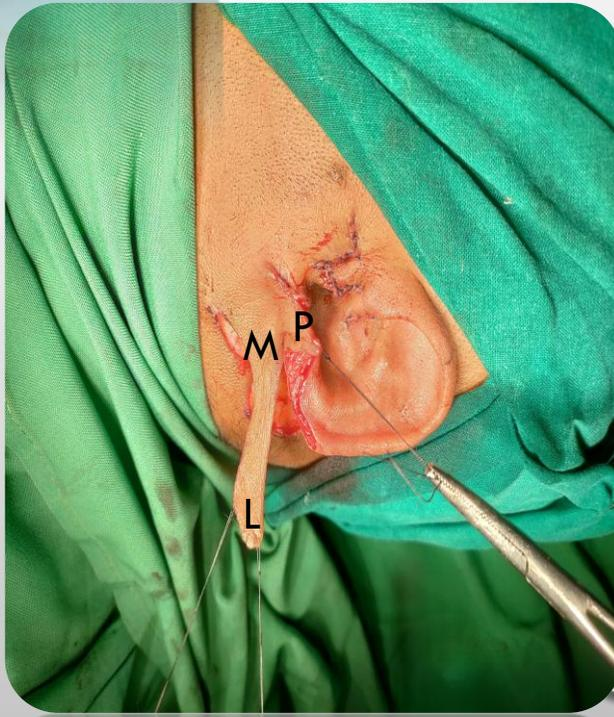

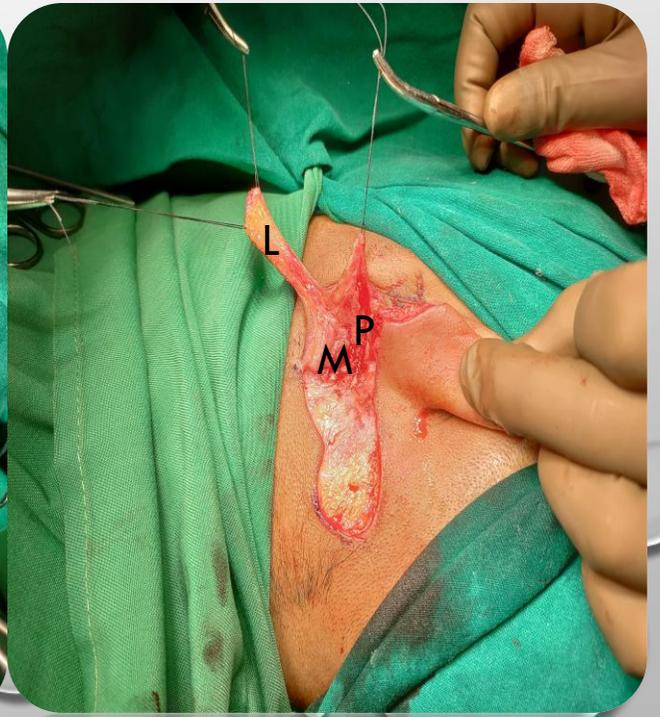

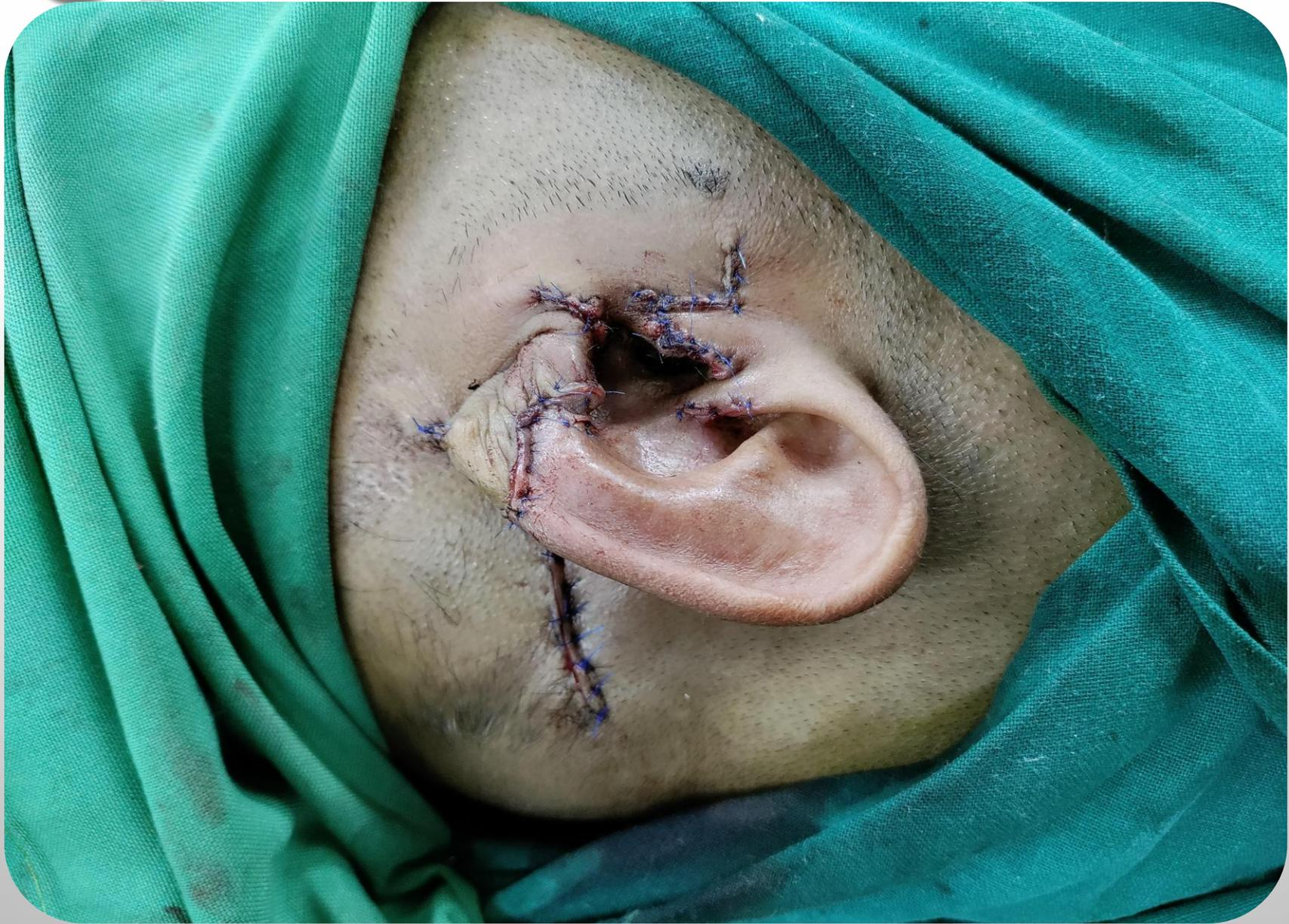

# POST OP



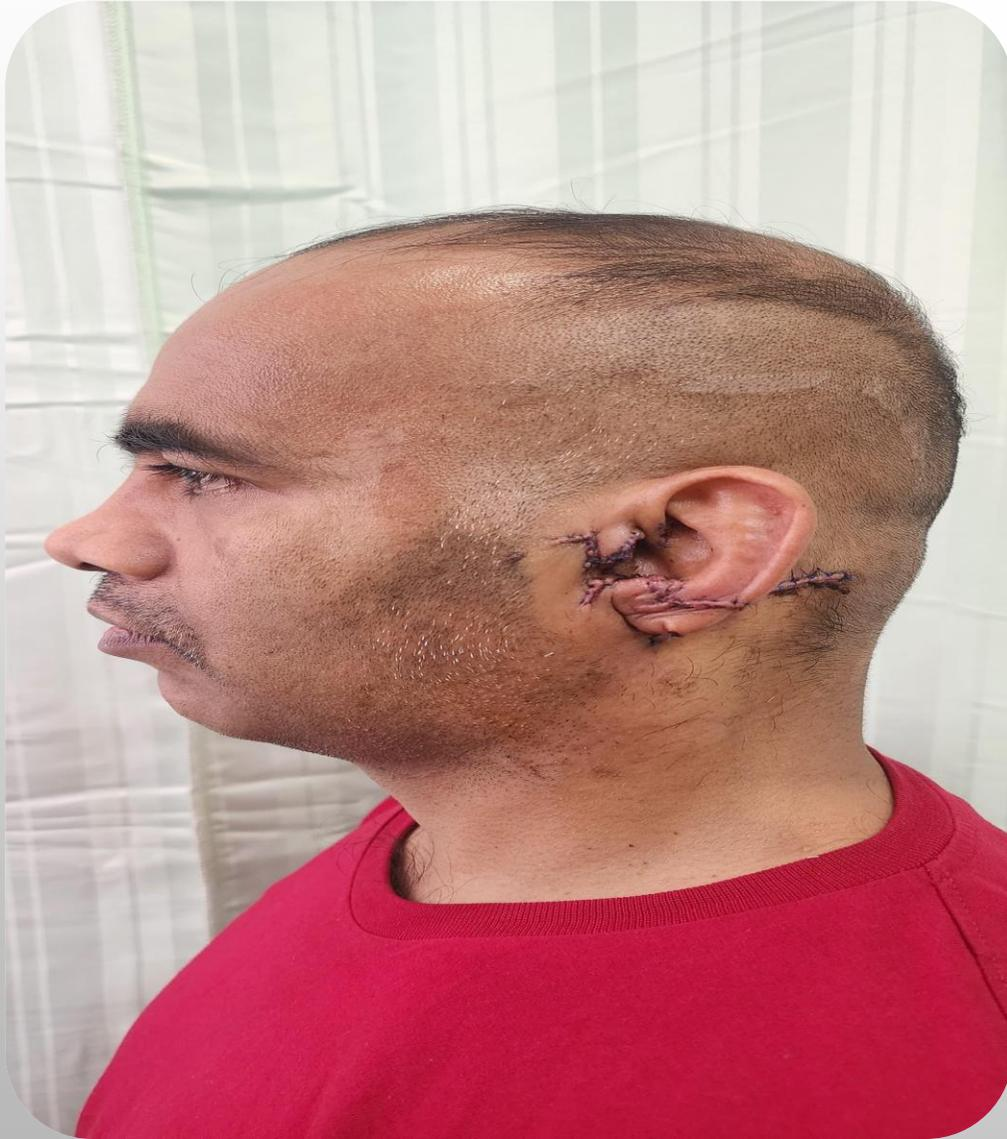

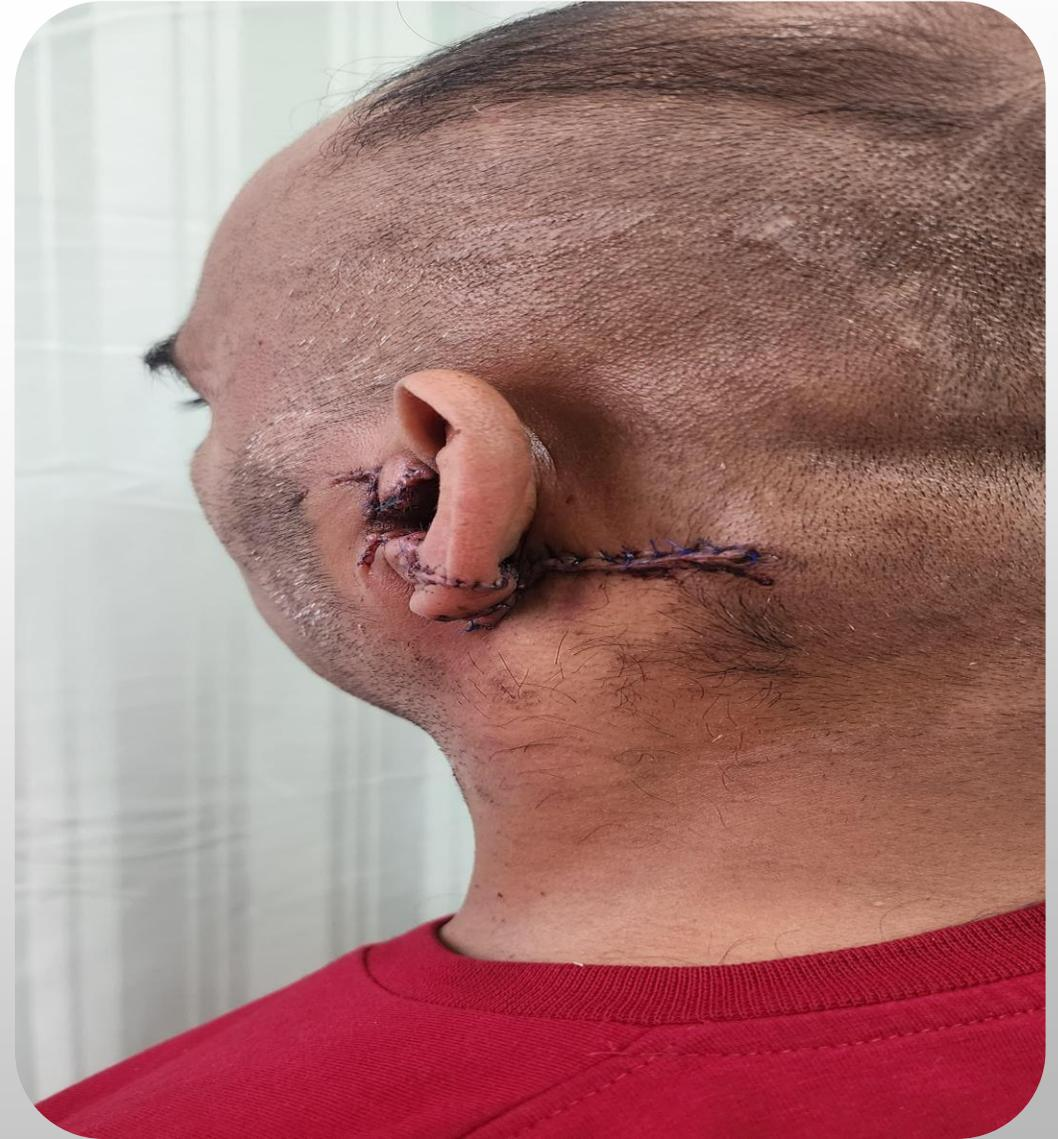

# FOLLOW UP



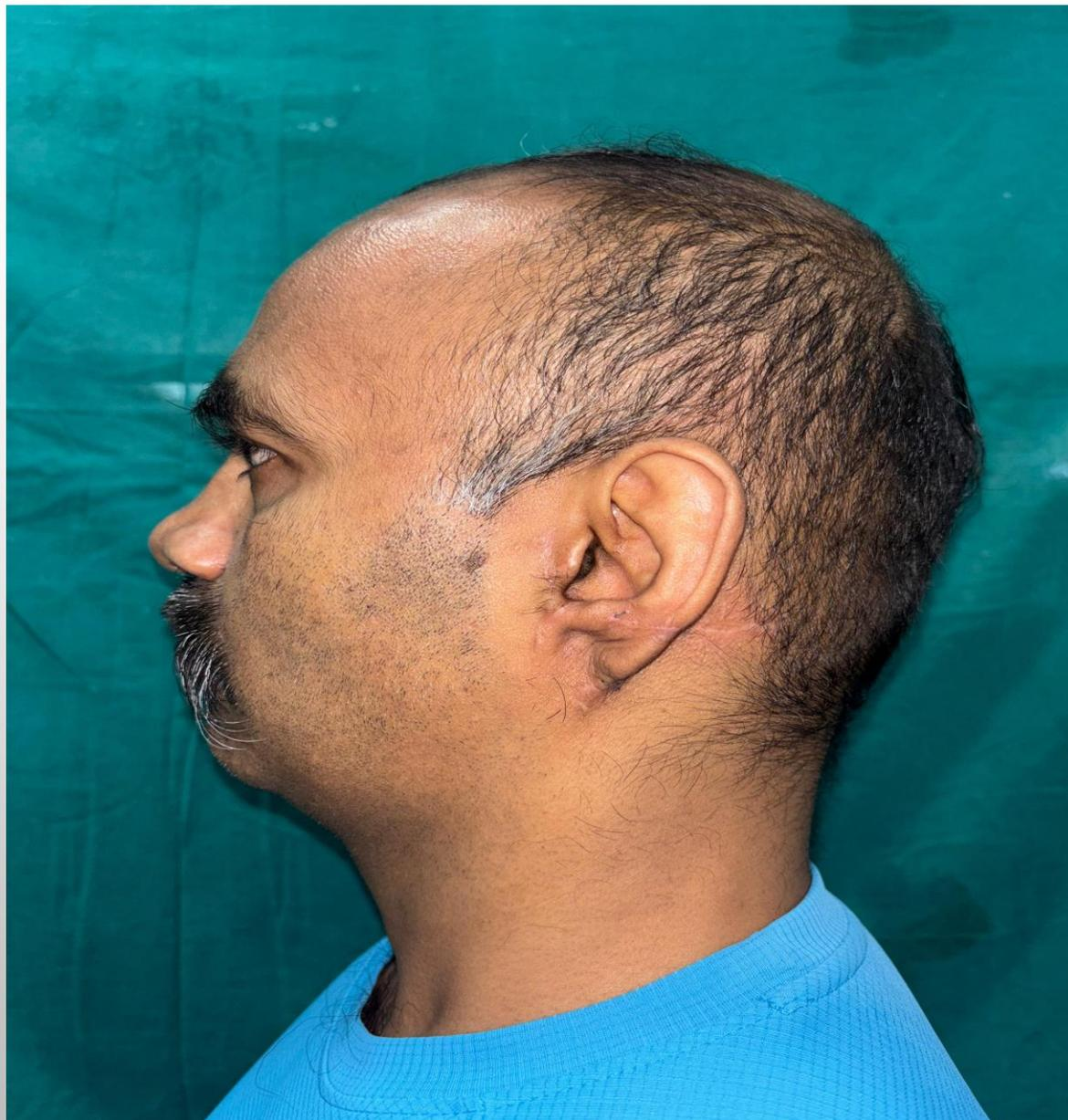

**HOMODIGITAL NV SKEW SLIDING TRANSPOSITION FLAP**



# CASE PRESENTATION

➤ 36Y/M

➤ RIGHT HAND DOMINANT

➤ CUT INJURY TO RIGHT THUMB



# VOLAR OBLIQUE AMPUTATION - THUMB



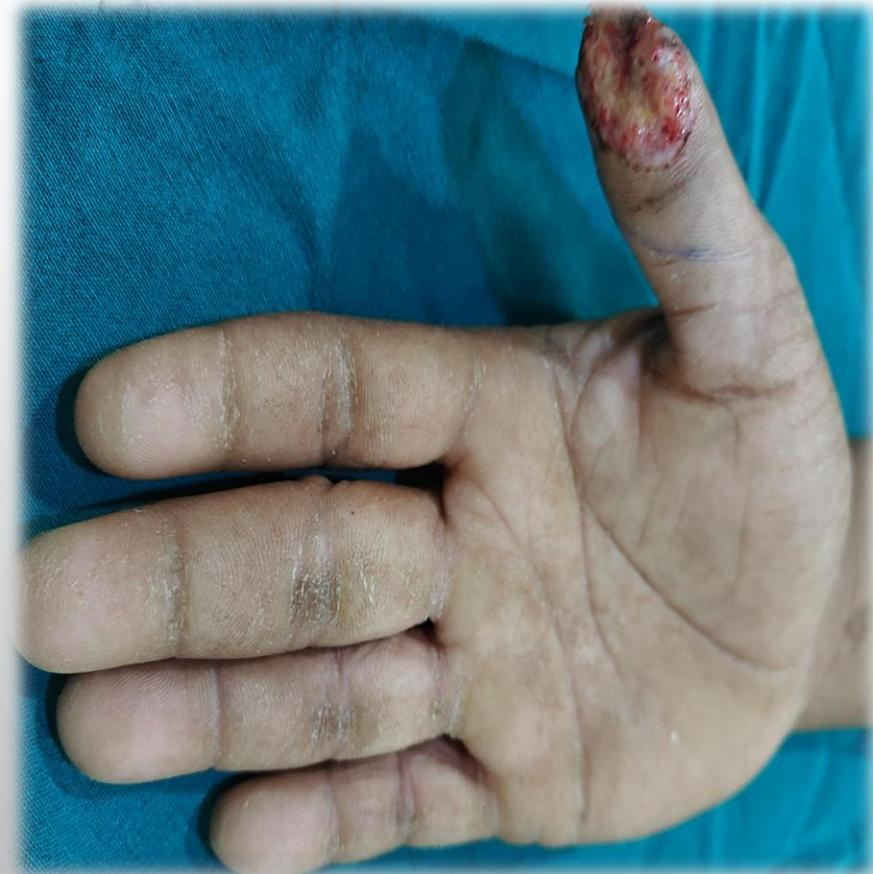

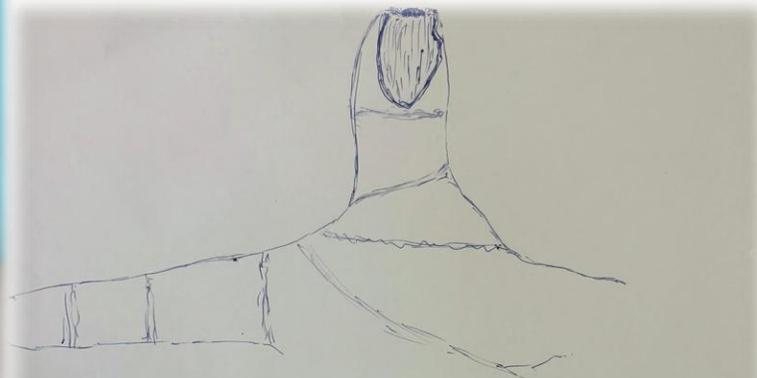

VOLAR ASPECT



DORSUM



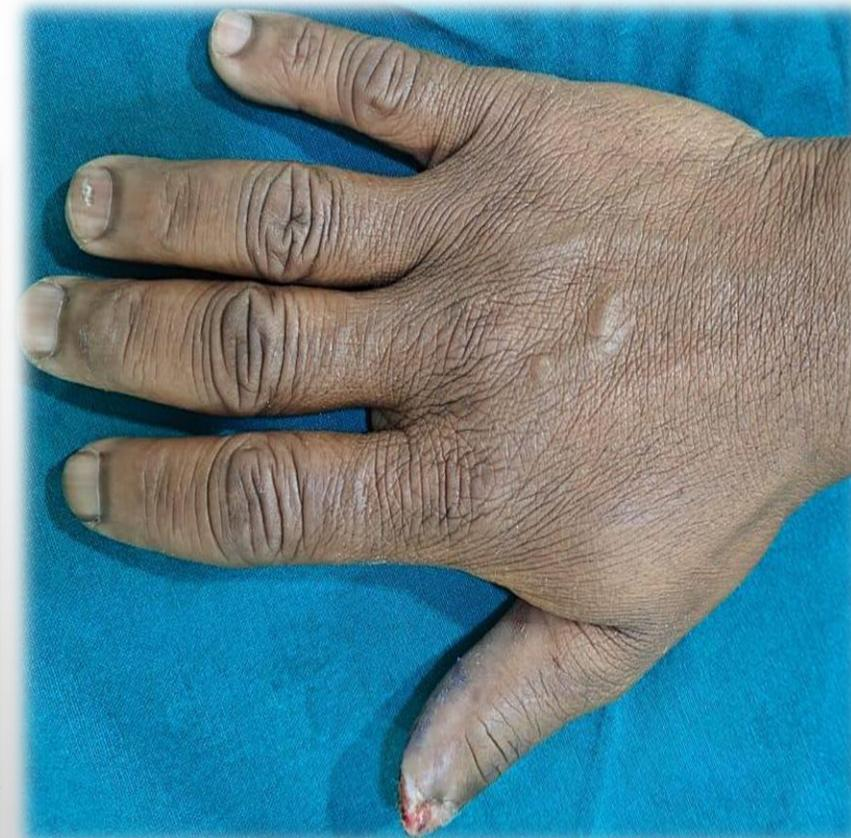

# FLAP MARKING

